Broncoaspiración por carbón activado.

ert Ametller, A; Tarrés Abella,M; Feria Gil,R;
ó Lluch, C; Jiménez Oya,J; Sánchez Ginés,A.









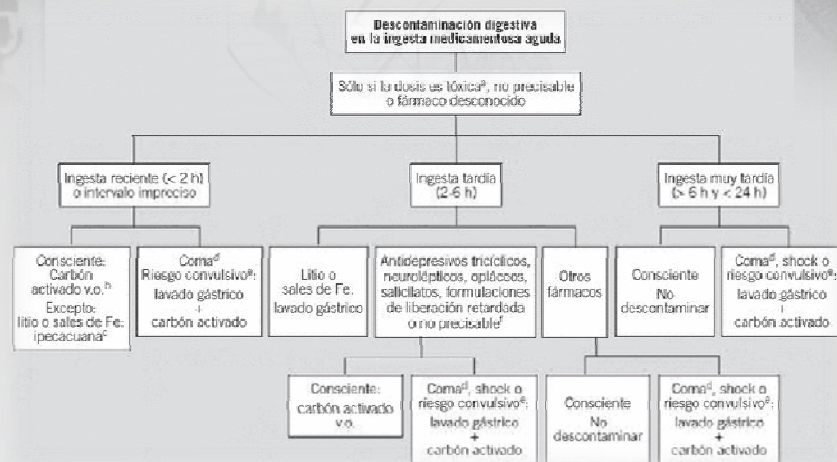

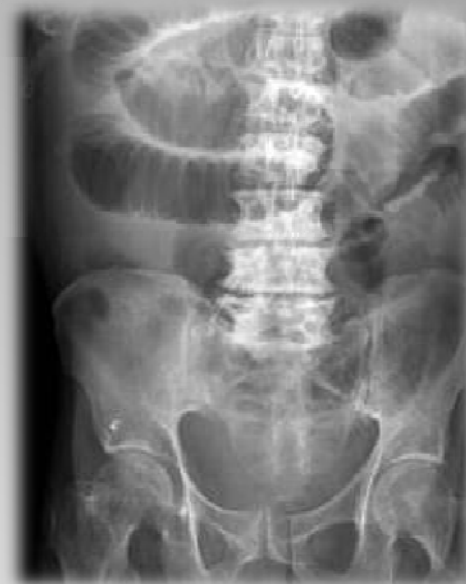

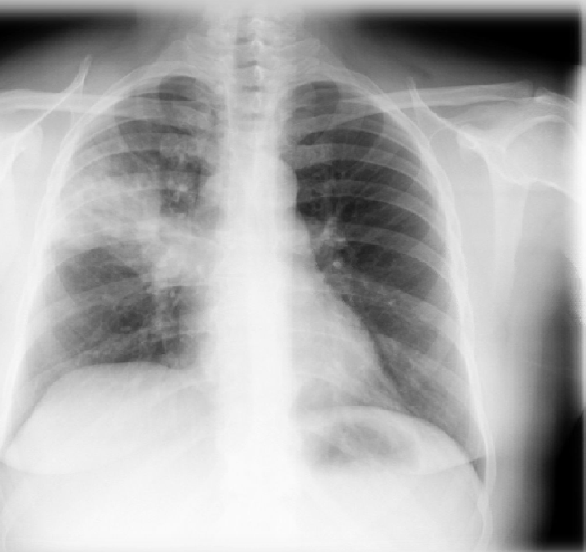

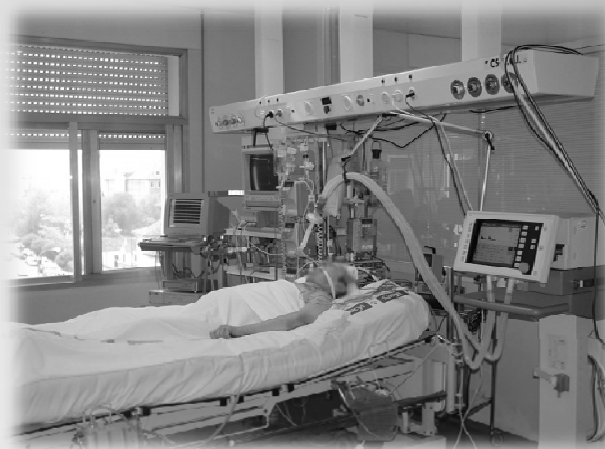

35 años

02:46



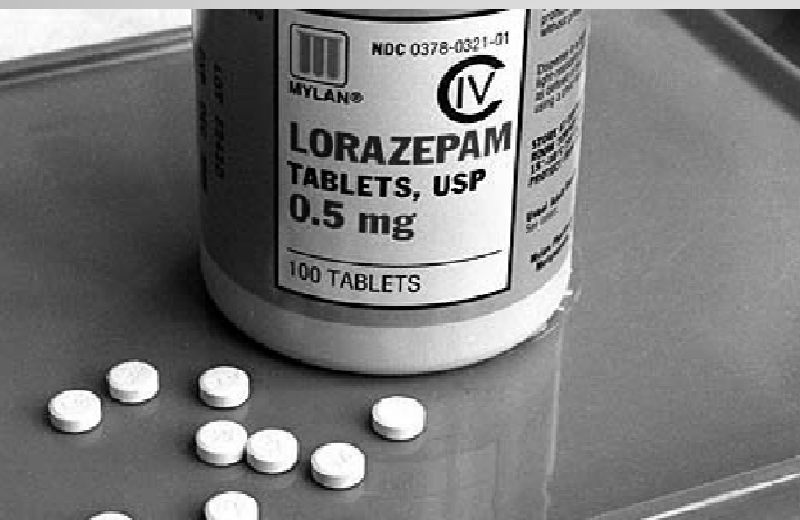

Apertura ocular	Espontánea	Tras una orden	Al dolor	Ninguna		
	4	3	2	1		
Respuesta verbal	Orientada	Confundida	Palabras inadecuadas	Ininteligible	Ninguna	
	5	4	3	2	1	
Respuesta motora	Obedece órdenes	Localiza el dolor	Retirada al dolor	Flexión al dolor	Extensión al dolor	No hay respuesta
	6	5	4	3	2	1

9:00

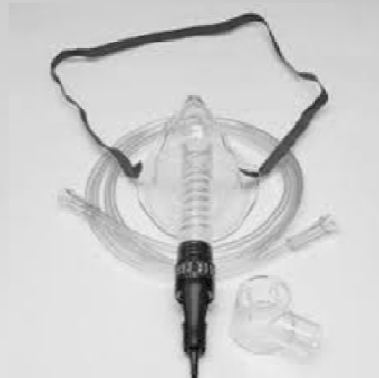

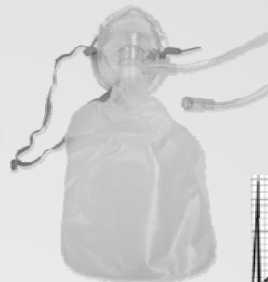

GCS:8



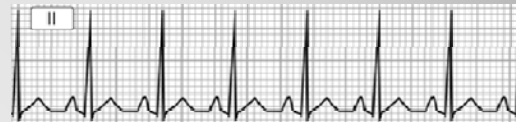

DECUBITO
portatil
D





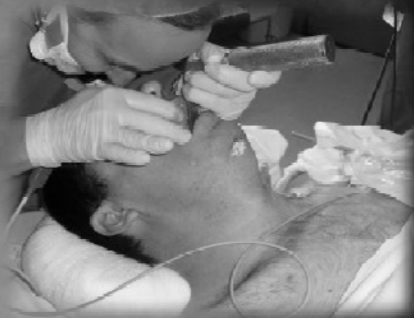

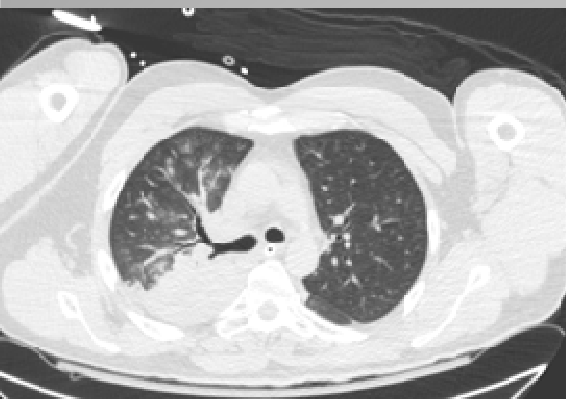

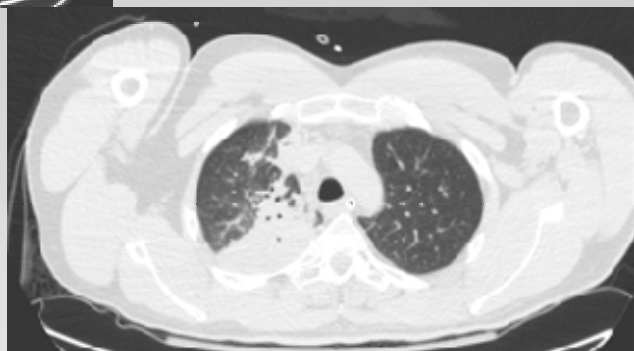

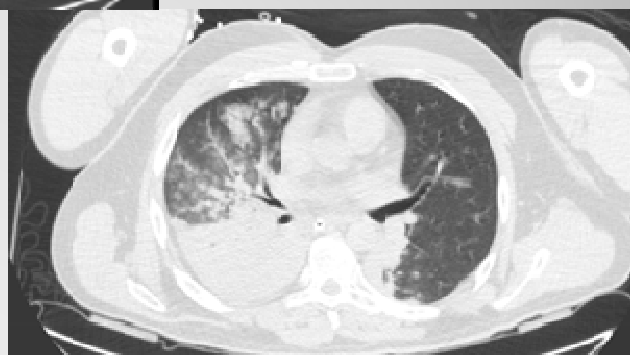

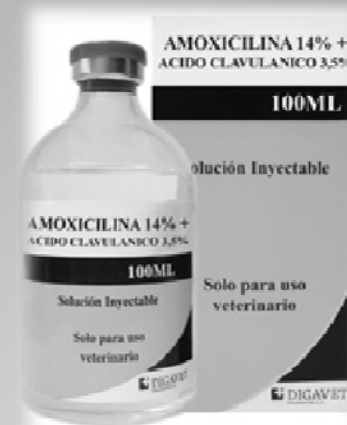

IOT
20/08

Traqueostomía
06/09

Decanulación
22/09

Septiembre 2016

Domingo	Lunes	Martes	Miércoles	Jueves	Viernes	Sábado
28	29	30	31	1	2	3
4	5	6	7	8	9	10
11	12	13	14	15	16	17
18	19	20	21	22	23	24
25	26	27	28	29	30	1



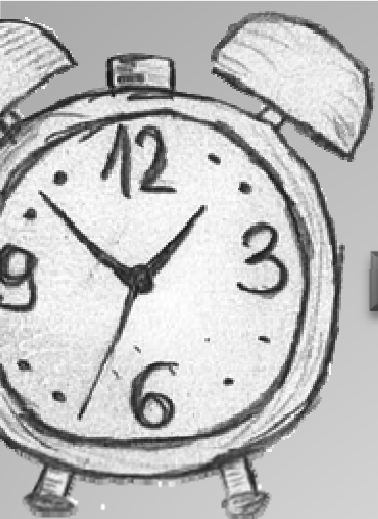

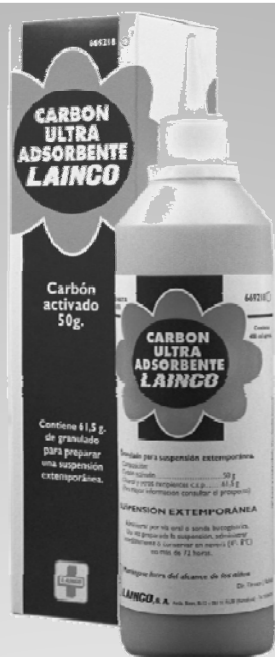

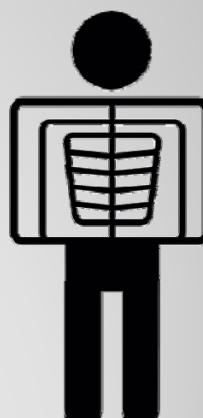

GRACIAS
ARIGATO
SHUKURIA
JUSPAXAR
DANKSCHEEN
TASHAKKUR ATU
SUKSAMA
EKKHMET
GRABANI
MEHRBANI
PALDIES
BOLZİN
MERCİ
THANK
YOU
BİYAN
SHUKRIA
TINGKI
YAQHANYELAY
CHALELA
NURUN
SNACHALUYA
WABECCA
MAYENA
HUI
YUSPILGAR ATAM
ATTO
MAAKE
LAH
KOMAPSUMNIDA
MERASTAWN
GAEJYUG
AGUYJE
FAKRAUE
GOZAIMASHITA
EFCHARISTO
TAVYAPUCH
MEDAWKESE
BAIRKA
MARETO
MINMONCHAR
UNALCHEESH
SPAGIDQ
DENKRUJA
NENACHALUYA
HATUR
GUR
ERD-GU
SHONG